Familial Ankyloglossia (Tongue-tie): A Case Report

Saeid Morowati*1, Mobin Yasini2, Reza Ranjbar2, Ali Asghar Peivandi3, and Mohsen Ghadami4

¹Research Center for Human Genetics, Baqiyatallah University of Medical Sciences, Tehran, Iran
²Research Center of Molecular Biology, Baqiyatallah University of Medical Sciences, Tehran, Iran
³Faculty of Medicine, Shahid Beheshti University of Medical Sciences, Tehran, Iran
⁴Medical Genetics Department, Faculty of Medicine, Tehran University of Medical Sciences, Tehran, Iran

Received: 11 May 2008; Received in revised form: 8 Nov. 2008; Accepted: 9 Feb. 2009

Abstract- Ankyloglossia (tongue-tie) is a congenital anomaly with a prevalence of 4–5% and characterized by an abnormally short lingual frenulum. For unknown reasons the abnormality seems to be more common in males. The pathogenesis of ankyloglossia is not known. The authors report a family with isolated ankyloglossia inherited as an autosomal dominant or recessive trait. The identification of the defective gene(s) in these patients might reveal novel information on the pathogenesis of this disorder.

© 2010 Tehran University of Medical Sciences. All rights reserved.

Acta Medica Iranica 2010; 48(2): 123-124.

Key words: Ankyloglossia; tongue-tie; inheritance patterns

Introduction

Ankyloglossia, commonly known as tongue-tie, is a congenital anomaly characterized by an abnormally short lingual frenulum. The phenotype varies from absence of clinical significance to rare complete ankyloglossia where the ventral part of the tongue is fused to the floor of the mouth (1). There is no uniform definition or grading system to describe tongue-tie.

Management of ankyloglossia is controversial. The abnormally short lingual frenulum may result in varying degree of decreased tongue mobility. Tongue-tie has been suggested to cause breast-feeding difficulties (sore nipples, poor infant weight gain, early weaning), speech disorders (impaired articulation), problems with deglutition and dentition, oral-motor dysfunction and social issues related to the limited function of the tongue (2). There is no consensus regarding the indications, timing or method of surgical repair for ankyloglossia (3)

Tongue-tie can be considered a relatively common anomaly with a prevalence of approximately 4–5%. For unknown reasons the abnormality seems to be more common in males with male to female ratio of 2.5:1.0 (4, 5 and 6).

The pathogenesis of ankyloglossia is not known. Ankyloglossia can be a part of certain rare syndromes such as X-linked cleft palate (OMIM 303400) (7) and van der Woude syndrome (OMIM 119300) (8). Most often ankyloglossia is seen as an isolated finding in an otherwise normal child. Maternal cocaine use is reported to increase the risk of ankyloglossia to more than threefold (4).

In this case report, we describe a family with isolated ankyloglossia inherited as an autosomal dominant or autosomal recessive trait. This family consisting of five generations in which five individuals had ankyloglossia inherited as an autosomal dominant or recessive trait. Except a report by Keizer (1952) who described a Dutch family in which 13 persons in 3 generations had ankyloglossia and there were many instances of male-to-male transmission, there is no other report of familial ankyloglossia in the OMIM.

Case Report

Our cases were diagnosed in Baqiyatallah Subspecialty Hospital in Tehran. As shown in the pedigree (Figure 1), in the fourth generation there are 4 offsprings (3 females and one male) of which 2 females and the male are affected by congenital ankyloglossia. The history shows that they all underwent frenuloplasty procedure and now they talk normally without any articulation problem.

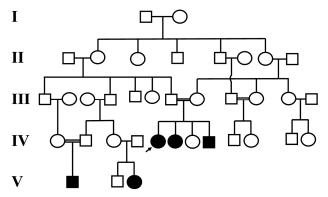

Figure 1. Pedigree of patients affected with familial ankyloglossia

Discussion

Ankyloglossia or 'tongue-tie' is a relatively common finding in the newborn population and represents a significant proportion of breastfeeding problems. This anomaly is characterized by the attachment of the tongue to the floor of the mouth. The condition is the result of a failure in cellular degeneration leading to a much longer anchor between the floor of the mouth and the tongue. In the reported pedigree, ankyloglossia seems to be inherited as an autosomal dominant trait with incomplete penetrance or due to an autosomal recessive trait. Based on previous reports ankyloglossia is known to be more common in males (4-6). In our pedigree there seem to be unaffected individuals who have passed the condition on to affected offspring. The non-affected parents of affected offspring may be explained incomplete penetrance, by expressivity or due to a recessive trait.

Except tongue-tie and defect in articulation we didn't find any other symptom or anomalies in our cases so our report differs from previously described cases which had fibrous bands associated with congenital abnormalities such as anencephaly, tracheooesophageal fistula, patent foramen ovale or strong family histories of cleft palate.

the defective identify gene(s) ankyloglossia in these patients linkage analysis should be feasible. Obvious candidate genes causative for nonsyndromic ankyloglossia include TBX22 gene "a T-box transcription factor gene" mutated in X-linked cleft palate and ankyloglossia (9) and LGR5 gene "an orphan G protein-coupled receptor gene" associated with neonatal lethality and ankyloglossia in mice (10). Although in this pedigree the number of patients is limited but here in contrast to previous reports the number of female patients is more than males.

Tongue-tie is in most cases a relatively harmless condition and the treatment (if even needed) is often relatively simple and safe. However, the identification of the defective gene(s) causing ankyloglossia might reveal novel information about craniofacial embryogenesis and the pathogenesis of this disorder.

References

- 1. Horton CE, Crawford HH, Adamson JE, Ashbell TS. Tongue-tie. Cleft Palate J 1969;6:8-23.
- 2. Lalakea ML, Messner AH. Ankyloglossia: does it matter? Pediatr Clin North Am 2003;50(2):381-97.
- 3. Messner AH, Lalakea ML. Ankyloglossia: controversies in management. Int J Pediatr Otorhinolaryngol 2000;54(2-3):123-31.
- 4. Harris EF, Friend GW, Tolley EA. Enhanced prevalence of ankyloglossia with maternal cocaine use. Cleft Palate Craniofac J 1992;29(1):72-6.
- 5. Messner AH, Lalakea ML, Aby J, Macmahon J, Bair E. Ankyloglossia: incidence and associated feeding difficulties. Arch Otolaryngol Head Neck 2000;126(1):36-9.
- 6. Ricke LA, Baker NJ, Madlon-Kay DJ, DeFor TA. Newborn tongue-tie: prevalence and effect on breast-feeding. J Am Board Fam Pract 2005;18(1):1-7.
- 7. Moore GE, Ivens A, Chambers J, Farrall M, Williamson R, Page DC, et al. Linkage of an X-chromosome cleft palate gene. Nature. 1987;326(6108):91-2.
- 8. Burdick AB, Ma LA, Dai ZH, Gao NN. van der Woude syndrome in two families in China. J Craniofac Genet Dev Biol 1987;7(4):413-8.
- 9. Braybrook C, Doudney K, Marçano AC, Arnason A, Bjornsson A, Patton MA, et al. The T-box transcription factor gene TBX22 is mutated in X-linked cleft palate and ankyloglossia. Nat Genet 2001;29(2):179-83.
- 10. Morita H, Mazerbourg S, Bouley DM, Luo CW, Kawamura K, Kuwabara Y, et al. Neonatal lethality of LGR5 null mice is associated with ankyloglossia and Cell Biol gastrointestinal distension. Mol 2004;24(22):9736-43.